

APPROVED	C.A. FIG.	
BY	CLASS	SUBCLASS
DRAFTSMAN		

1/8

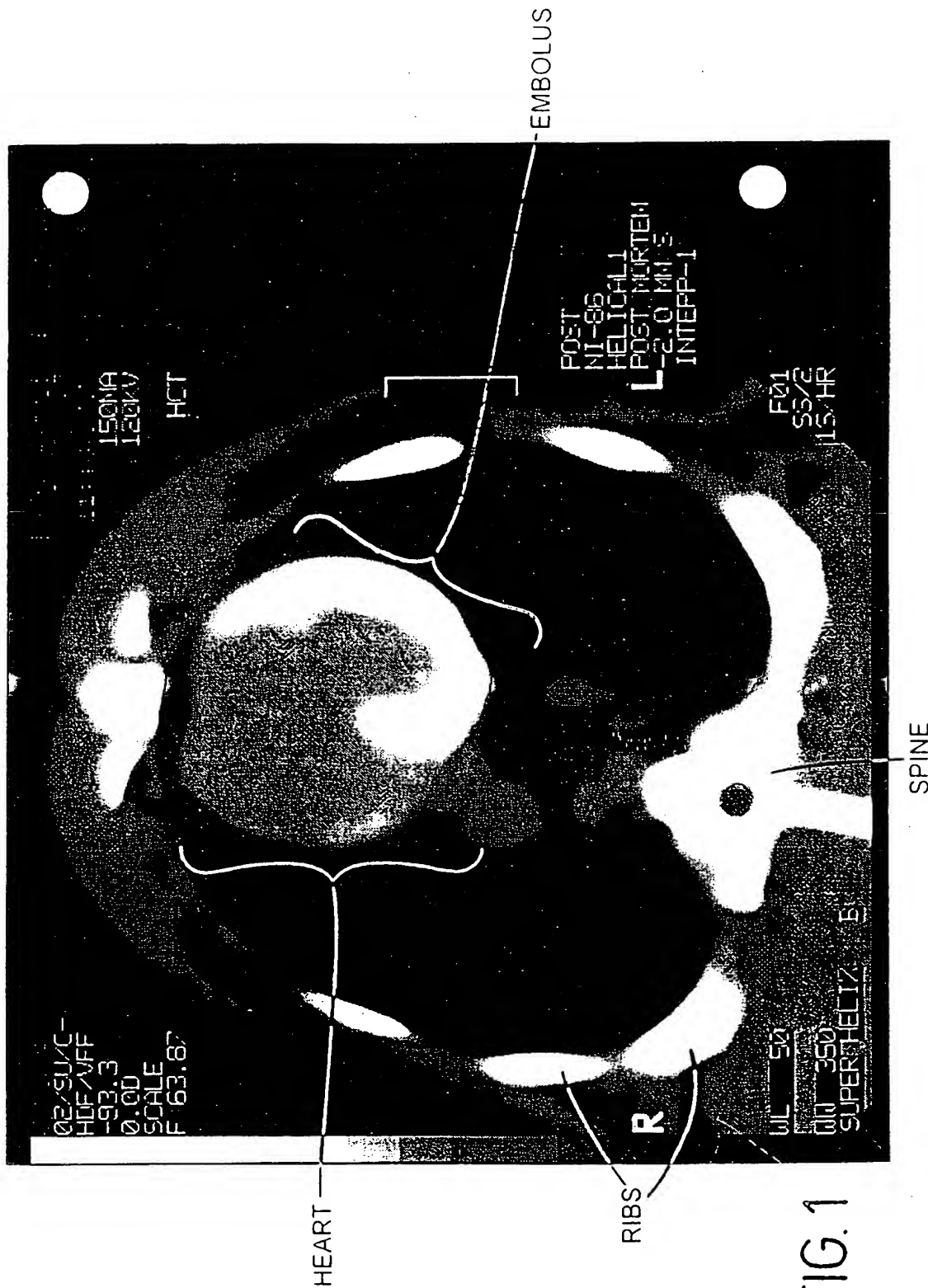

FIG. 1

2/8

APPROVED	C.G. FIG.
BY	CLASS
DRAFTSMAN	SUBCLASS

DRAFT - PENDING



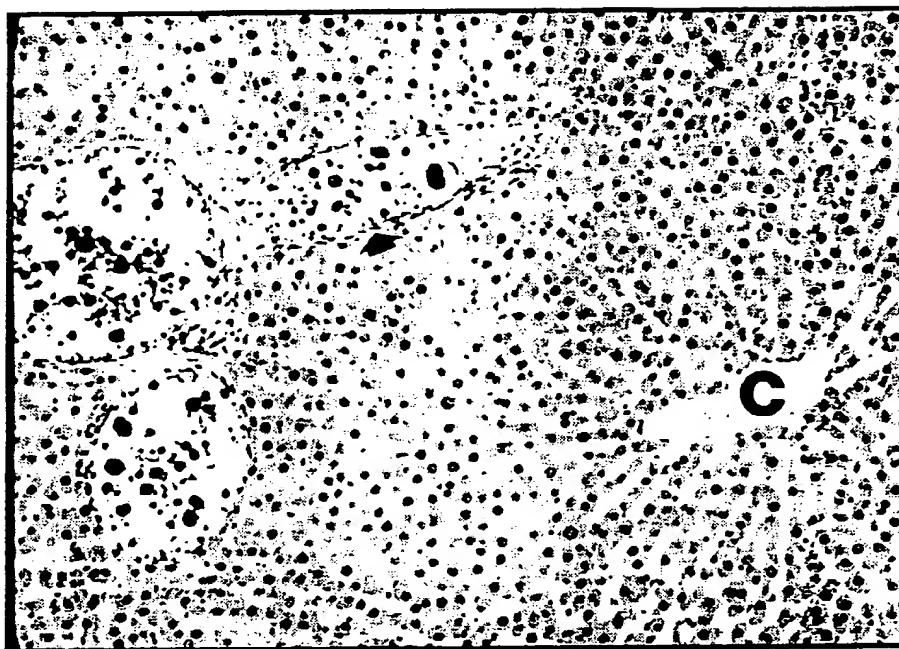

LIVER EMBOLIZATION
WITH HA

FIG. 2

3/8

APPROVED	C.C. FIG.	
BY	CLASS	SUBCLASS
DRAFTSMAN		

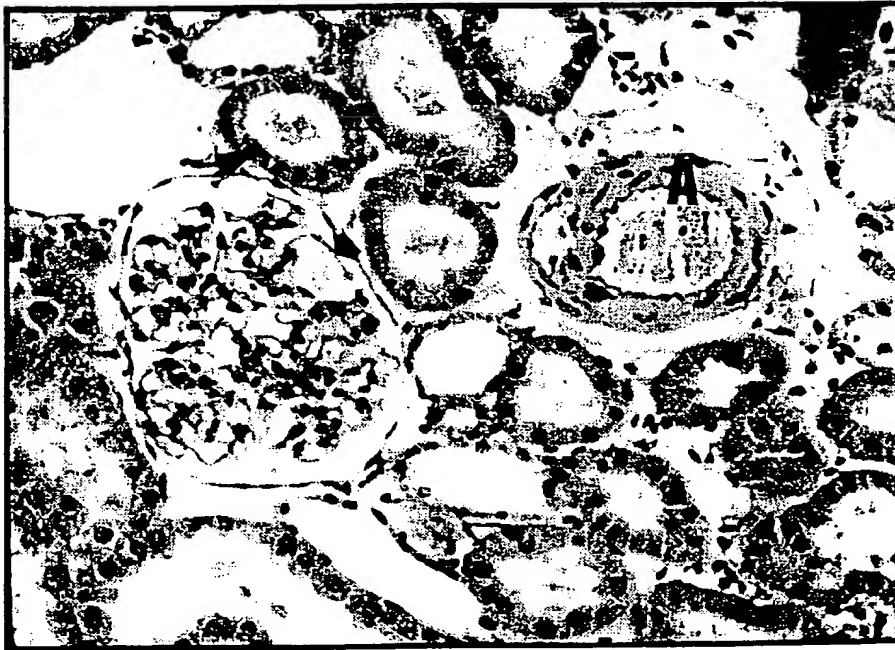

KIDNEY EMBOLIZATION
WITH HA

FIG. 3

4/8

APPROVED	O.G. FIG.	
BY	CLASS	SUBCLASS
DRAFTSMAN		



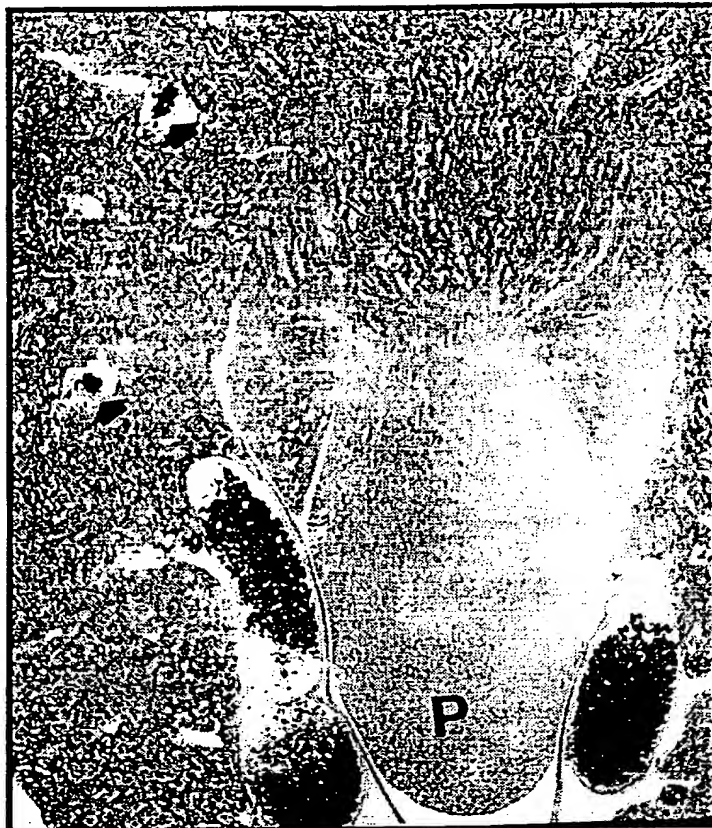

GLOMERULAR CAPILLARY
EMBOLIZATION WITH HA

FIG. 4

1215201 00000000

5/8

Effective embolization of the common femoral artery of the rabbit with capillary and <.25 mm PVA particles

APPROVED	O.G. FIG.
BY	CLASS (SUBCLASS)
DRAFTSMAN	



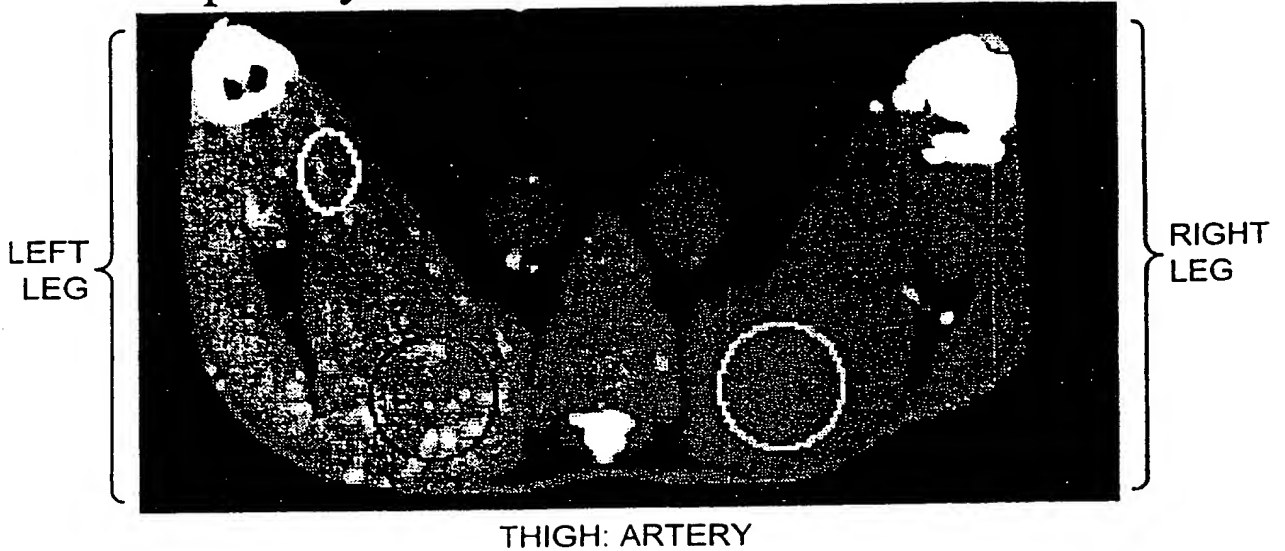

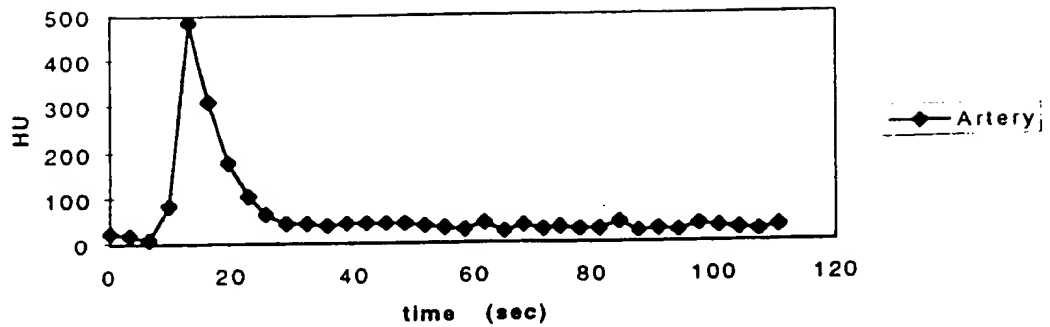

Thigh: PVA VS CAP



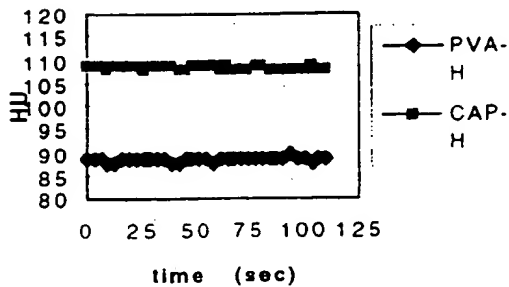

Thigh: PVA VS CAP

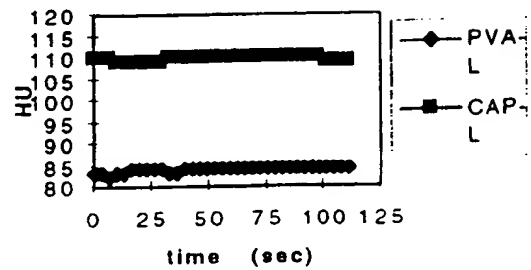

FIG. 5

6/8

APPROVED	DRAFT	FIG.
BY	CLASS	SUBCLASS
DRAFTSMAN		

EMBOLECTOMY

EMBOLIZATION
RT & LT RENAL ARTERIES

FIG. 6

RENAL ARTERY



DSA



CT

718

CATHETER IN DESCENDING AORTA



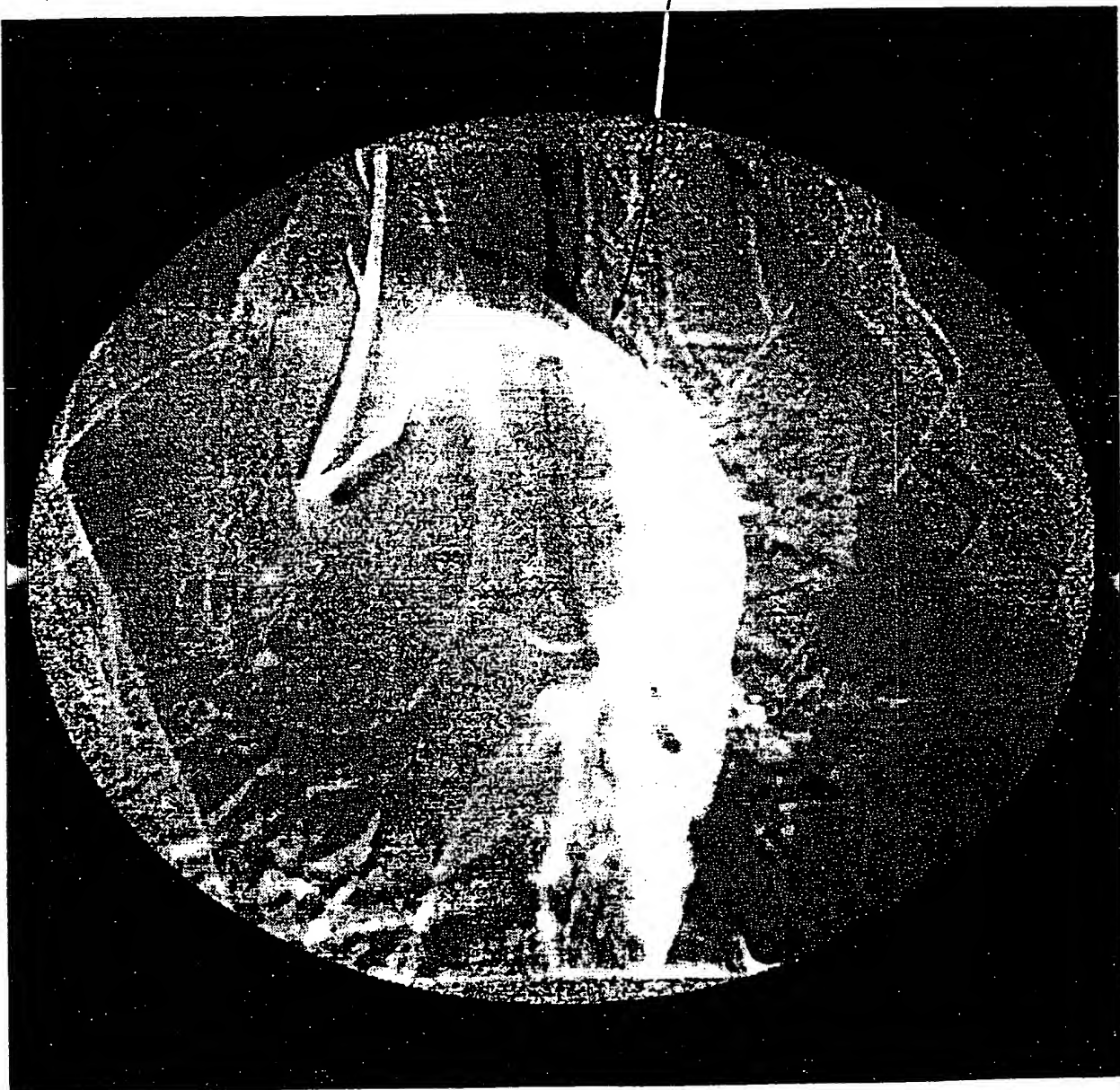

APPROVED	O.G. FIG.	
BY	CLASS	SUBCLASS
DRAFTSMAN		

[illegible]

CT SCAN



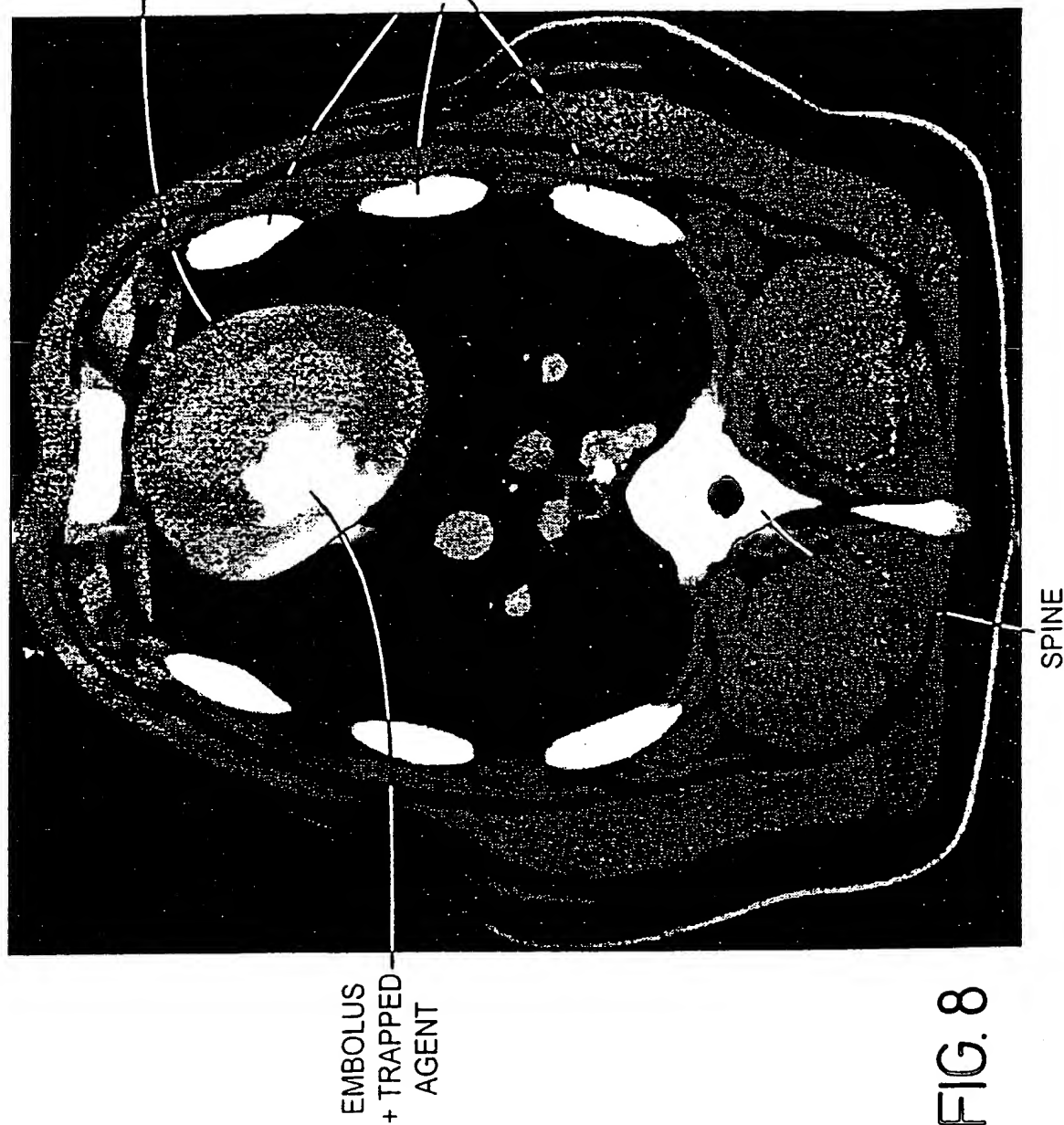

866